Helicobacter pylori in the population of the developmental age

Maciorkowska E. ¹ A,E,F*, Gładka A. ² B,C,D, Roszko-Kirpsza I.¹ E

- 1. Department of Developmental Age Medicine and Paediatric Nursing, Medical University of Bialystok, Poland
- 2. University Children's Hospital, Bialystok, Poland

A - Conception and study design, B - Data collection, C -Data analysis, D - Writing the paper,

 $E-Review \mbox{ article, } F$ - Approval of the final version of the article

ABSTRACT

Helicobacter pylori – Gram-negative rod, discovered more than 30 years ago, has a proven influence on inflammation of gastric and duodenal mucosa. The worldwide prevalence of H. pylori infection in the human population is estimated at 50% and is considered to be one of the most frequent bacterial infections in people. Many studies suggest that infection takes place in the early childhood within the family. The gastric mucosa is its natural habitat. In last time more and

more findings about existence of this bacteria in another places of gastrointestinal tract and correlation with many diseases, especially an inflammation of oral cavity. The percentage of H. pylori detectability in the oral cavity ranges from 0 to 100%. Thus, more studies aimed at final determination of the bacterium reservoir in the oral cavity seem to be necessary. **Keywords:** Helicobacter pylori, oral cavity, children, dental plaque, saliva

DOI: 10.5604/01.3001.0009.5138

*Corresponding author: Medical University of Bialystok Department of Developmental Age Medicine and Paediatric Nursing 37 Szpitalna str. 15-295 Białystok, Poland Tel.: +48 856865065; e-mail: emaciorkowska@o2.pl

Received: 08.04.2016 Accepted: 26.04.2016 Progress in Health Sciences Vol. 6(1) 2016 pp 165-170 © Medical University of Białystok, Poland

INTRODUCTION

The first findings about Helicobacter pylori (H. pylori) dated back to the beginnings of 80-ties in the 19th century when Polish scientist, Walery Jaworski, described a spiral bacterium living in the gastric juice. In 1982 year, Australian researchers, Marshall and Warren, proved a correlation between H. pylori infection and inflammation of gastric and duodenal mucosa. The scientists were awarded with the Nobel Prize for their discovery in 2005 year. In 1994 year, International Agency of Research on Cancer recognized H. pylori as a cancerogen of class I in pathogenesis of gastric cancer [1]. More and more findings about a correlation between H. pylori infection and blood and skin diseases or cardiovascular and respiratory disorders have been reported recently [2,3].

Much attention has been paid to *H. pylori* presence in the oral cavity and its role in inflammation of the oral cavity. The bacterium is most frequently isolated from periodontal pockets[4]. It has been proven *H. pylori* is always present in the pockets deeper than 4mm [5]. Apart from gingivitis and periodontal diseases, *H. pylori* accompanies such pathologies of the oral cavity as thrush, coated tongue or halitosis. A correlation has also been found between *H. pylori* infection and subjective symptoms of burning, numbness and dry mouth [6].

H. pylori bacterium discovered more than 30 years ago has not been completely described and still is an object of the scientific research which contributes to presenting new aspects of pathogenesis of many diseases.

Characteristics of a microorganism

H. pylori is a Gram-negative rod occurring in morphological forms: spiral (a vegetative form) and coloidal (a mould spore). In favorable conditions, a coloidal form can transform to a vegetative form [7]. In his study Cai et al. proved that *H. pylori* strains were able to form a biofilm too [8].

According to updated knowledge, a human being is a main carrier of this bacterium, and mucus covering the gastric mucosa is its natural habitat (Fig. 1, Fig. 2). Its survival is possible due to the production of urease and local alkalization of the environment. According to Lewis, besides urease, pathogencity of *H. pylori* depends on the vacuolizing cytotoxin VacA, protein CagA, adhesion ability, flagelle and antygens [7].

Epidemiology of *H. pylori* infection

The worldwide prevalence of H. pylori infection in the human population is estimated at 50% and is considered to be one of the most

frequent bacterial infections in people. Polish epidemiological data on its prevalence in 2004 year carried out within the target project ordered by the Ministry of Health and the Committee of Scientific Research (CZ No. 08-19, No. contract: C007/P05/2000) entitled: *Helicobacter pylori* infection in Poland – Epidemiological studies in children and adults with regard to risk of stomach and duodenal ulcers and stomach cancer' proved infection in 84% of adults and 32% of children up to 18 years old [9].

H. pylori infection is spread via person-toperson transmission by either the oral-oral, gastrooral and fecal-oral route. The oral-oral route depends mainly on environmental factors. *H. pylori* present in the dental plaque can be transmitted due to inadequate hygiene of the oral cavity or use of the same soiled crockery and cutlery [10,11].

In people, one of gastric and/or duodenal mucosa reactions to *H. pylori* infection is inflammation of these organs. Intensity of inflammation and its clinical symptoms depend on virulence of strains, density of bacterium colonization in the stomach as well as the host's immune response.

Virulence of *H. pylori* bacterium is conditioned by its gen structure and specific geneencoded proteins taking part in the process of ongoing gastric mucosa inflammation. The study of bacterium genome performed by Maciorkowska et al. in the families H. pylori infected proved a correlation between the vacA genotype of Helicobacter pylori and intensification and activity of gastritis. The grade of inflammatory lesions found in antral mucosa was differentiated and depended on the alleles reported. The greatest differentiation of lesions was reported in patients with allele s1 (antral gastritis of severe and medium grade was found in 61.0% of the examined and low grade gastritis in 10.2%), while in case of allele s2, lesions were less differentiated, but of high and moderate intensity. In 60% of cases, alleles m1 and m2 were associated with antral inflammation of high activity.

In the patients examined, s1m2 genotype of *H. pylori* vacA was most frequently reported in both children and parents. The presence of s1m2genotype was associated with the high grade and high activity of inflammation. Additionally, the study proved a high percentage of familial infections with the same strain (68%). The genotype vacA of bacterium strains identical to that in mothers was found in most of the children (68.2%) [12].

Huddles of small children in families with many children, sharing a bed and a bedroom with infected siblings, toys and objects soiled with gastric contents affect the route of transmission. Professional exposure of nurses and physicians performing endoscopy has also been included in this group. The fecal-oral route is caused by contamination of the water sources with feces and the presence of *H. pylori* on the surface of the sewage pipes, forming a biofilm [13].

Low socioeconomic status, bad sanitary conditions, improper hygiene habits with regard to age still remain risk factors of this bacterium infection [7,14]. This thesis is confirmed by the higher prevalence of this infection in the developing countries (about 70%) and lower in the developed countries (about 30%) [14]. Incidence of the infection increases with age, intensifies in the second ten years of life and is comparable in men and women. In children, the highest percentage of the infected is reported in the first year of age and in the 13-18-year-olds [9]. The high percentage of the one-year-olds suggests that infection takes place in the early childhood within the family. A close contact between parents and children plays a key role in this infection. Many authors highlight the transmission of the infection via the parentschildren route. They indicate that the risk increases when a mother is infected with *H. pylori* [12]. It has been assumed that there is no transmission of the infection neither in a fetus's life nor in the first six months of life, because a mother's antibodies passed onto a child protect it for about 6-7 months [15,16].

Diagnosis methods of *H. pylori*

Shortly after the discovery of the bacterium in the stomach by Marshall and Warren, the studies proved that H. pylori occurred in other sites of the gastrointestinal tract. In 1989 year, the bacterium was cultured from the material obtained from the oral cavity [17]. In 1997 year, the first complete sequence of *H. pylori* genome was established, which facilitated the isolation of the bacterium DNA. Since then the numerous studies have been performed showing that the bacterium rod exists in the saliva, supragingival and subgingival dental plaque, gingival and periodental pockets, pulp, oral mucosa and dorsal surface of the tongue as well as in various other lesions of the oral cavity and neoplastic lesions [18,19]. Another diagnostic test was determination of H. pylori antibodies in the saliva, though the opinions about this method are contradictory. Some researchers found this method comparable to complete blood analysis, while other scientists entirely inadequate. Currently, this method is neither applied nor recommended in clinical practice due to its low sensitivity and specificity.

H. pylori infection is diagnosed by means of invasive investigations including gastroscopy with a biopsy. Mucosa bioptates obtained can be used in an urease test, histopathological examination and bacterium culture. Non-invasive methods include the assessment of specific IgG antibodies with a serological test or an urea breath test - unavailable in many health centers due to its cost as well as the examination of H. pylori antigens in the feces [20]. Widely available evaluation of serum IgG antibodies may only be used in epidemiological studies and does not reflect factual infection with the bacterium in a patient during this examination.

In *H. pylori* infection diagnostics, biomolecular methods can be used where samples of saliva, gastric juice or feces are taken. DNA fragments encoding CagA and VacA toxins can be multiplied by the method of polimerase chain reaction (PCR) due to determination of specific primers for individual areas in the bacterium genome. This method is characterized by high sensitivity and specificity, though its high cost limits its availability and usage [20,21].

Since saliva is the material easy to obtain and store [21], present examinations concentrate on working out other methods using the material from the oral cavity. The latest publications have provided information about tests detecting urease (HPS) or flagellin (HPF) in the saliva [22]. Regarding the fact that *H. pylori* infection may be contracted in early childhood, younger and younger children with dyspeptic symptoms in the medical history have to be examined with a fast, noninvasive and painless test. Saliva tests seem to meet these criteria as well as other methods being currently worked out may find their application in pediatric diagnostics. This is important because of changes in the oral cavity due to the bacterium present in the oral cavity. It has been suggested that H. pylori presence influences the condition of oral mucosa, dentition or even correlates with chronic tonsilitis [23].

DISCUSSION

Determination of *H. pylori* presence in the oral cavity suggests further examinations should be performed to answer the question whether its presence influences pathological processes in the oral cavity or reversely – inflammation of the oral mucosa facilitates the bacterium colonization and whether infection of the oral cavity coexists simultaneously with gastritis. To date conclusions have been divergent despite numerous studies conducted. The percentage of *H. pylori* detectability in the oral cavity ranges from 0 to 100% [18]. This may be due to various diagnostic methods and techniques and sites of sample collection for examination.

The studies performed by Ding et al. in adults proved that *H. pylori* infection found in the oral cavity was reported in 60% of the examined regardless the sex, age or the higher incidence of the infection in people with periodontal diseases and caries [24].

In other studies conducted in the group of 101 people, this bacterium presence in the dental plaque was determined in 65% of the examined while in the stomach, only in 50%. In people with periodontal diseases, the incidence of *H. pylori* was significantly higher in both the stomach and oral cavity. The simultaneous presence of Helicobacter in the dental plaque and the stomach was reported in 78% of people with periodontitis and 30% of healthy people [25].

To date studies carried out in children have referred mainly to a correlation between rods of *H. pylori* present in the oral cavity and caries. The studies performed among Chinese children have shown that inappropriate hygiene of the oral cavity is a significant factor of H. pylori infection, because this bacterium may contribute to the development of caries [26].

In children, the situation is slightly different, since children rarely develop parodentosis and the material collection from the gingival pocket is more superficial than in adults. Thus, some authors speculate that H. pylori occurs in the oral cavity in childhood but it should be sought in other sites than gingival pockets. Interestingly, Ogay et al. isolated the DNA material of rods in the inflamed dental pulp and suggested that canals of dental roots could be a reservoir of H. pylori in childhood [18]. Reversal migration of the bacterium from the stomach caused by reflux or vomits has been suggested. However, Parzęcka's et al. study performed among 146 children aged from 3 to 18 years old proved that the oral cavity was not always a reservoir of bacteria in case of reflux disease of the esophagus and H. pylori infection of gastric muscosa [27].

The study carried out by Namiot et al. in adults proved the presence of H pylori antigens in the dental plaque without coexisting gastritis in 23.5% of patients. [28]. This explains at least one of the research questions indicating a correlation between *H. pylori* infection in the oral cavity and gastritis.

It is worth pointing out that eradication of the bacterium from the stomach by means of the systemic therapy does not eradicate simultaneously the bacterium from the dental plaque [19].

Additionally, the study of Namiot et al. [29] concluded that despite removing the dental plaque, *H. pylori* antigens were still reported in the saliva. Dental treatment, check-up of periodontal health and maintaining adequate oral hygiene combine with systemic eradication of *H. pylori* can be effective prophilactic and therapeutical procedure in gastritis and *H. pylori*-related oral cavity infections as well as prevent from reinfections in both environments. Thus, more studies aimed at final determination of the bacterium reservoir in the oral cavity seem to be necessary.

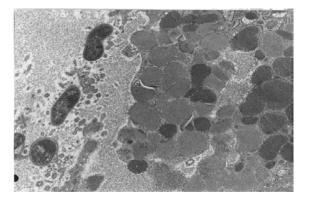

Figure 1. Gastric mucosa with H. pylori. Electron microscope. Magnification 7000 x (*E. Maciorkowska*)

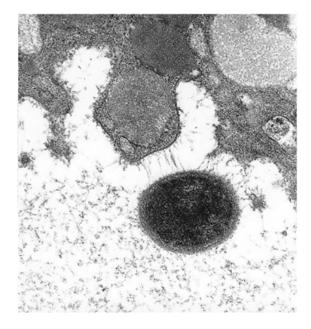

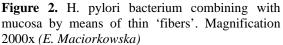

Current studies also concentrate on the forms of bacteria inhabiting the oral cavity and their influence on on-going pathological processes. The question whether cocoidal forms can be potentially dangerous should also be answered. To date various studies have given no equivocal answer. Duś et al. [13] presented transformation of a spiral form into a coloidal form observed in electron microscopy. The authors suggest that the detailed knowledge of transformation abilities will facilitate understanding of the mechanisms responsible for *H. pylori* infection and reinfection. Thus, further studies are required to determine processes regulating the phenomenon of the bacterium transformation.

CONCLUSIONS

Helicobacter pylori is an object of many studies, because prevalence of *H. pylori* infection in

the human population is very high and it is confirmed that this bacterium induces growing of gastric cancer. Last years, more and more findings about reservoir of H. pylori in the oral cavity are published. It creates possibility to answer the questions about the mechanisms responsible for *H. pylori* infection, but it requires more studies, especially in children.

Conflicts of interest

We declare that we have no conflicts of interest.

REFERENCES

- Urban J. Helicobacter pylori Characteristics and pathogenic factors. Dent Med Probl. 2010;47(4):482-6. (Polish)
- 2. Kikuchi T, Kobayashi T, Yamashita T, Ohashi K, Sakamaki H, Akiyama H. Eight-year followup of patients with immune thrombocytopenic purpura related to *H.pylori* infection. Platelets. 2011;22(1):61-4.
- Gong H, Shi Y, Zhou L, Tao L, Shi Y, Cao W, Cheng L. Helicobacter pylori infection of the larynx may be an emerging risk factor for laryngeal squamous cell carcinoma. Clin Transl Oncol. 2012 Dec;14(12):905-10.
- 4. Kignel S, de Almeida Pina F, Andre EA, Alves Mayer MP, Birman EG. Occurrence of Helicobacter pylori in dental plaque and saliva of dyspeptic patients. Oral Dis. 2005 Jan; 11(1):17-21.
- 5. Dye BA, Kruszon-Moran D, McQuillan G. The relationship between periodontal disease attributes and Helicobacter pylori infection among adults in the United States. Am J Public Health. 2002 Nov; 92(11):1809-15.
- 6. Gebara EC, Pannuti C, Faria CM, Chehter L, Mayer MP, Lima LA. Prevalence of Helicobacter pylori detected by polymerase chain of periodontitis patients. Oral Microbiol Immunol. 2004 Aug;19(4):277–80.
- Krawczyk KA, Górska EB, Jankiewicz U, Kowalczyk P. Helicobacter pylori as one of factor causing ulcers of the stomach and duodenum. Med Rodz. 2013;1:27-31. (Polish)
- Cai J, Huang H, Song W, Hu H, Chen J, Zhang L, Li P, Wu R, Wu C. Preparation and evaluation of lipid polymer nanoparticles for eradicating H. pylori biofilm and impairing antibacterial resistance in vitro. Int J Pharm. 2015 Nov; 495(2):728–37.
- Łaszewicz W. Wyniki badań nad zakażeniem Helicobacter pylori. Białystok: Trans Humana; 2004. pp.22,61. (Polish)
- 10. Shimada T, Ogura K, Ota S, Terano A, Takahashi M, Hamada E, Omata M, Sumino S, Sassa R. Identification of Helicobacter pylori in gastric specimens, gastric juice, saliva, and faeces of Japanese patients. Lancet. 1994 Jun

25;343(8913):1636-7.

- 11. Young KA, Allaker RP, Hardie JM. Morphological analysis of Helicobacter pylori from gastric biopsies and dental plaque by scanning electron microscopy. Oral Microbiol Immunol. 2001 Jun;16(3):178–81.
- Roszko I. Rodzinne zakażenie Helicobacter pylori w populacji regionu Polski północnowschodniej-badania morfologiczne i molekularno-genetyczne. Rozprawa doktorska. Akademia Medyczna w Białymstoku; 2006. pp.57-72. (Polish)
- Duś I, Dobosz T, Manzin A, Loi G, Serra C, Radwan-Oczko M. Role of PCR in Helicobacter pylori diagnostics and research – new approaches for study of coccoid and spiral forms of the bacteria. Postepy Hig Med Dosw. [Internet]. 2013 Apr 9;67:261-8. Available from: http://www.phmd.pl/ fulltxt.php?ICID=1044005 (Polish)
- Dyrla P, Gil J, Wojtuń S, Korszun K, Kasińska E, Mackiewicz A. Helicobacter pylori infection. Diagnosis and treatment. Pediatr Med Rodz. 2015;11(1):68-74. (Polish)
- 15. Kitagawa M, Natori M, Katoh M, Sugimoto K, Omi H, Akiyama Y, Sago H. Maternal transmission of Helicobacter pylori in the perinatal period. J Obstet Gynaecol Res. 2001 Aug; 27(4):225-30.
- 16. Sherman P, Czinn S, Drumm B, Gottrand F, Kawakami E, Madrazo A, Oderda G, Seo JK, Sullivan P, Toyoda S, Weaver L, Wu TC. Helicobacter pylori infection in children and adolescents: Working Group Report of the First World Congress of Pediatric Gastroenterology, Hepatology, and Nutrition. J Pediatr Gastroenterol Nutr. 2002;35 Suppl 2:S128-33.
- Kędzia A, Wierzbowska M, Kufel A. The activity of Dentosept and Dentosept A against Helicobacter pylori rods. Postępy Fitoterapii. 2007;1:2-6. (Polish)
- Ogaya Y, Nomura R, Watanabe Y, Nakano K. Detection of Helicobacter pylori DNA in inflamed dental pulp specimens from Japanese children and adolescents. J Med Microbiol. 2015 Jan;64(Pt 1):117-23.
- Kazanowska-Dygała M, Radwan-Oczko M. Prevalence of Helicobacter pylori in the oral cavity – a literature review. DENTAL FORUM. 2013;XXXXI(1):79-82. (Polish)
- 20. Bartnik W, Celińska-Cedro D, Dzieniszewski J, Łaszewicz W, Mach T, Przytulski K, Skrzydło-Radomańska B. Guidelines from the Polish Society of Gastroenterology for the diagnosis and treatment of Helicobacter pylori infection. Med Prakt. [Internet]. 2014;5: 46–60. Available from: http://www.mp.pl/gastrologia/ wytyczne/ show.html?id=100685 (Polish)
- 21. Urban J. Helicobacter pylori diagnostic

methods and therapy. Dent Med Probl. 2010;47(4):487-95. (Polish)

- 22. Wang XM, Yee KC, Hazeki-Taylor N, Li J, Fu HY, Huang ML, Zhang GY. Oral Helicobacter pylori, its relationship to successful eradication of gastric H.pylori and saliva culture confirmation. J Physiol Pharmacol. 2014 Aug;65(4):559-66.
- 23. Hwang MS, Forman SN, Kanter JA, Friedman M. Tonsillar Helicobacter pylori colonization in chronic tonsillitis: systematic review and meta-analysis. JAMA Otolaryngol Head Neck Surg. 2015 Mar;141(3):245-9.
- 24. DingYJ, Yan TL, Hu XL, Liu JH, Yu CH, Li YM, Wang QY. Association of Salivary Helicobacter pylori Infection with Oral Diseases: a Cross-sectional Study in a Chinese Population. Int J Med Sci. 2015 Sep; 12 (9):742-7.
- 25. Al Asqah M, Al Hamoudi N, Anil S, Al Jebreen A, Al-Hamoudi WK. Is the presence of Helicobacter pylori in the dental plaque of patients with chronic periodontitis a risk factor for gastric infection? Can J Gastroenterol. 2009 Mar;23(3):177–9.
- 26. Liu Y, Lin H, Bai Y, Qin X, Zheng X, Sun Y, Zhang Y. Study on the relationship between Helicobacter pylori in the dental plaque and the occurrence of dental caries or oral hygiene index. Helicobacter. 2008 Aug;13(4):256–60.
- 27. Parzęcka M, Szaflarska-Popławska A, Gorzkiewicz M. Presence of Helicobacter pylori in the oral cavity of children and adolescents. Gastroenterol Pol. 2012;19(3):95-8. (Polish)
- 28. Namiot A, Leszczyńska K, Namiot DB, Bucki R, Kemona A, Chilewicz M, Namiot Z. The clinical importance of Helicobacter pylori antigens detected in the dental plaque and feces. Prog Health Sci. 2015;5(2):24-9. (Polish)
- 29. Namiot DB, Leszczyńska K, Namiot A, Leszczyńska UM, Bucki R, Milewski R, Namiot Z. The Influence of Oral Health Status and Dental Plaque Removal Practices on the Occurrence of Helicobacter Pylori Antigens in Saliva. Dent Med Probl. 2013;50(3):275-81. (Polish)